Torticollis is a painful condition of the cervical spine associated with sustained rotary deformity of the neck. Upon admission, the patient's syndrome had proven resistant to conventional treatments such as physical therapy and Botox injections. Careful physical examination confirmed that there was underlying neuropathy.

Admission - 25 / 10 / 2000

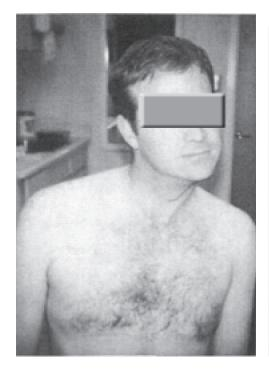

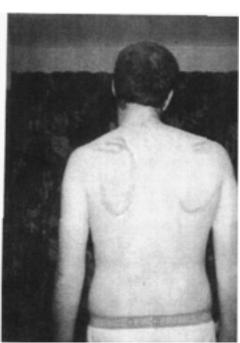

During Treatment - 9 / 11 / 2000

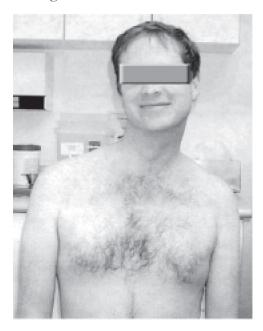

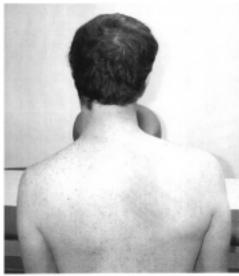

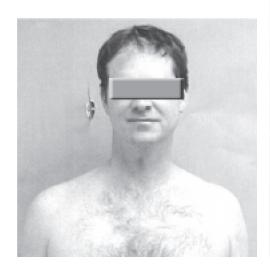

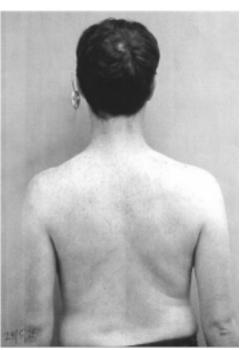

To date, the patient has received 13 treatments of Intramuscular Stimulation (IMS).

 $\ensuremath{\mathbb{C}}$  iSTOP - Institute for the Study and Treatment of Pain - 2002